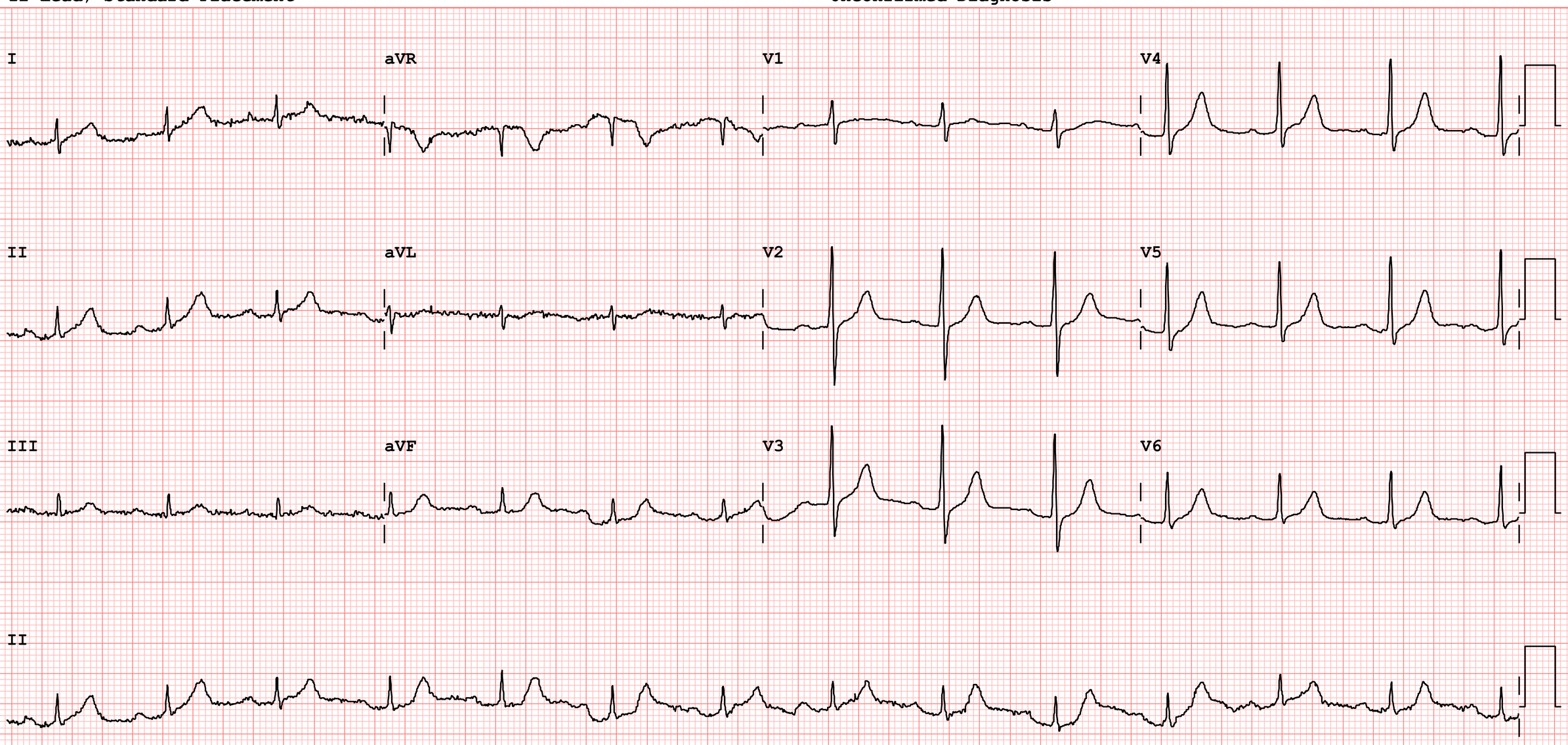
TAKUR MOHANSINGH 07/09/2020 14:58:19

75 Years Male SRINIVASA HEART CENTRE,HNK,WGL.

Rate	82	. SINUS RHYTHM	normal P axis, V-rate 50- 99
RR	732	. BORDERLINE LOW VOLTAGE, EXTREMITY LEADS	all extremity leads <0.6mV
PR	210	. ABNORMAL R-WAVE PROGRESSION, EARLY TRANSITION	QRS area>0 in V2
QRSD	82		
QT	359		
QTcB	420		
QTcF	398		
--AXIS--			
P	69		
QRS	62		
T	48		

- OTHERWISE NORMAL ECG -

12 Lead; Standard Placement Unconfirmed Diagnosis



Device: Speed: 25 mm/sec Limb: 10 mm/mV Chest: 10.0 mm/mV F 60~ 0.15-150 Hz 100B CL P?